Published online 2014 February 18.

Hydrops fetalis

Maryam Moradian, MD^{1,*}

¹Rajaie Cardiovascular, Medical and Research Center, Iran University of Medical Sciences, Tehran, IR Iran **Corresponding author*: Maryam Moradian, MD, Rajaie Cardiovascular, Medical and Research Center, Iran University of Medical Sciences, Tehran, IR Iran. Tel/Fax: +98-2123922170, E-mail: maryam_moradian2008@yahoo.com

Received: January 6, 2014; Accepted: February 1, 2014

Keywords:Hydrops Fetalis; Tachycardia

1. Introduction

A 30-year-old pregnant woman referred for the evaluation of fetal arrhythmia to our Fetal Echocardiography Laboratory. The following images were obtained. **Based** on the fetal echocardiography, what is the diagnosis?

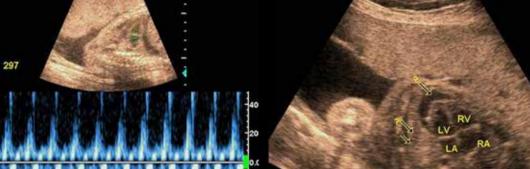

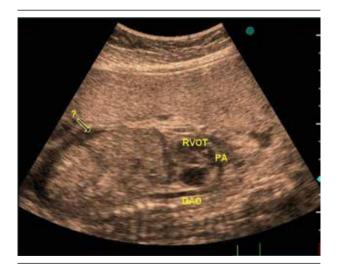

2. Answer

The fetal heart rate is 297 beats per minute [supraventricular tachycardia (SVT)], and there is accumulation of fluid in the plural and abdominal cavities. Consequently, the fetus is suffering from hydrops fetalis.

3. Comment

Hydrops fetalis is found in about one per 2000 births and is categorized as immune or nonimmune hydrops. Cardiac arrhythmias, especially SVT, flutter, heart block, and Wolff-Parkinson-White syndrome are among the important causes of nonimmune hydrops.

Financial Disclosure

There is no financial disclosure.

Copyright © 2014, Iran University of Medical Sciences. This is an open-access article distributed under the terms of the Creative Commons Attribution License, which permits unrestricted use, distribution, and reproduction in any medium, provided the original work is properly cited.

Photo Quiz